RSNA

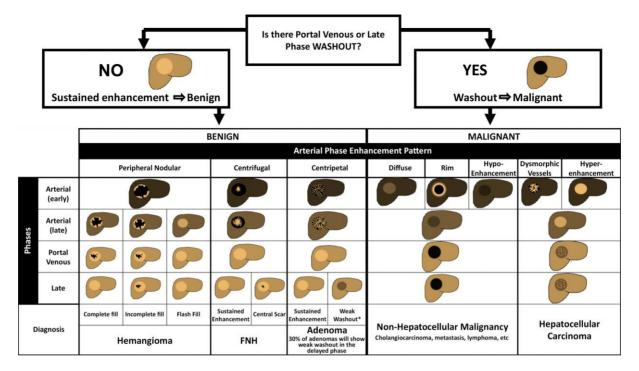

Figure 1. Algorithm for analysis of enhancement characteristics of focal liver lesions for characterization with CEUScontrast agent–enhanced US. Weak washout in a benign adenoma is an exception to the rule that washout is associated with malignancy. *FNH* = focal nodular hyperplasia. (Adapted, with permission, from reference 9.)

Burrowes DP, Medellin A, Harris AC, Milot L, Wilson SR. Contrast-enhanced US Approach to the Diagnosis of Focal Liver Masses. Radiographics. 2017 Sep-Oct;37(5):1388-1400. doi: 10.1148/rg.2017170034. PMID: 28898188.

Burrowes DP. Published Online: September 12, 2017 https://doi.org/10.1148/rg.2017170034

RadioGraphics